

MedPharmRes



Journal of University of Medicine and Pharmacy at Ho Chi Minh City homepage: http://www.medpharmres.vn/ and http://www.medpharmres.com/

Case report

The laparoscopic surgery results of isolated enteric duplication in the transverse mesocolon: A case report

Duy Duc Vu^a, Thanh Nguyen Hoai Dinh^{a*}, Hieu Trung Dao^b

^aPediatric Surgery Department, University of Medicine and Pharmacy at Ho Chi Minh City, Ho Chi Minh City, Vietnam; ^bDepartment of General Surgery, Children's Hospital #1, Ho Chi Minh City, Vietnam.

Received September 03, 2021: Revised November 09, 2021: Accepted December 01, 2021

Abstract: Introduction: Enteric duplication cysts found throughout the alimentary tract are rare congenital mass lesions, which usually share a common wall with the gastrointestinal tract. However, many cases of isolated enteric duplication (IED) cysts, reported in the literature, are without any attachment to the gastrointestinal tract. We report a case of an IED cyst located in the transverse mesocolon, which was successful treatment with laparoscopy, in Children's Hospital #1, Ho Chi Minh City, Vietnam. Case presentation: A girl turned 3 years old presented with dull abdominal pain and vomiting. Abdominopelvic computed tomography revealed a lesion located around duodenojejunal flexure with a thick wall. Laparoscopy detected a mobile cystic mass found on the mesentery of the transverse colon, which was not connection or attachment to any part of the adjacent intestine. Histopathology of the cyst wall was compatible with an EDC. Conclusion: The IED cyst is an unusual phenomenon that confuse with other diagnosis in clinical. The definitive diagnosis of IED is based on histopathology. Laparoscopic resection of the cyst is the preferred treatment.

Keywords: isolated enteric duplication; duplications of the alimentary tract; epithelial lining.

1. INTRODUCTION

Enteric duplications are rare congenital mass lesions found throughout the alimentary tract with the incidence of 1 in 4500 autopsies [1, 2]. They are formed between the 4th and 8th weeks of gestation but their etiology is still unknown [3]. These lesions were first described in the 18th century [1]. Since the article of William Ladd in 1937 [4], the term duplications of the alimentary tract has been used for those anomalies having three characteristics: a well-developed coat of smooth muscle, an epithelial lining representing some type of intestinal tract mucosa and intimate anatomic association with some portion of the gastrointestinal tract [1, 2]. Several cases of enteric duplications without any attachment to the alimentary tract, they were called "isolated enteric duplication" (IED), have been reported [3, 5-21]. We present the first case of an IED cyst which was located in the

transverse mesocolon and review the literature regarding the clinical aspects of this anomaly.

2. CASE REPORT

A 3-year-old girl with no remarkable past medical or surgery history presented with recurrent dull pain in the epigastric area for almost one year and non-bilious emesis for 1 day. She had not received any medical care for this situation. On examination, the girl was fully conscious and had normal vital signs. Her abdomen was soft, neither distended nor tender and no mass was palpable. Laboratory investigations showed liver function, pancreatic enzymes and other hematological tests were within normal ranges. Abdominal ultrasound revealed a retroduodenal cystic lesion measuring 35 mm × 23 mm with thick wall resembling the

^{*}Address correspondence to Thanh Nguyen Hoai Dinh at the Pediatric Surgery Department, University of Medicine and Pharmacy at Ho Chi Minh City, Vietnam; E-mail: dhthanh.ntngoainhi20@ump.edu.vn

gastrointestinal wall. The lesion contained fluid of increased echogenicity suggesting hemorrhage (Figure 1).

Contrast-enhanced abdominopelvic computed tomography (CT) scan showed a well-limited cyst, which has an enhancing thick wall, measuring $23 \text{ mm} \times 29 \text{ mm} \times 34 \text{ mm}$. The lesion was located around duodenojejunal flexure, anteroinferiorly to the tail and body of the pancreas. The lesion was of uniformly low attenuation in the center (Figure 2A and 2B). A duodenojejunal duplication cyst or a pancreatic pseudocyst was then suspected.

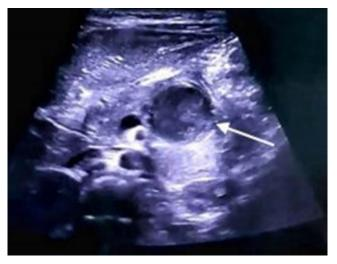

Figure 1. Abdominal ultrasound showing thick wall cyst (arrow)

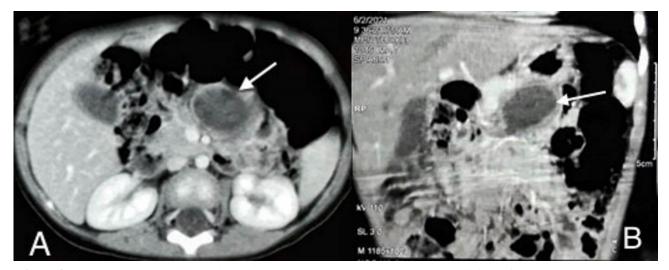

Figure 2. CT-scan showed an enhancing thick wall cyst (arrow) around the duodenojejunal flexure and the pancreas on transverse (A) and sagittal (B) slices

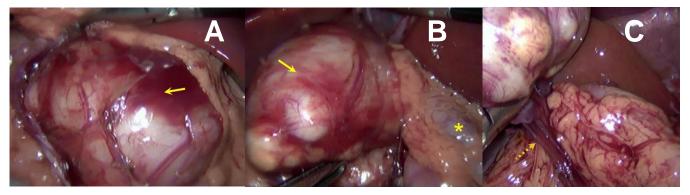

Figure 3. Laparoscopic exploration found a cyst (arrow) located on the mesentery of the transverse colon (asterisk) (A and B) with a distinct vascular pedicle (dotted arrow) originating from the transverse mesocolon (C)

At laparoscopy, a mobile cystic mass was found on the mesentery of the transverse colon in the vicinity of the duodenojejunal flexure (Figure 3A and 3B). The intestinal tract and the pancreas didn't have any connection with it. The mass was completely dissected free of bordering soft tissue without interrupting any normal intestinal or mesenteric structure. Its dedicated vascular pedicle originating from the transverse mesocolon and was simply cauterized and removed (Figure 3C).

The resected specimen had dimensions $3~\rm cm \times 3~\rm cm \times 2~\rm cm$, tense and suppurative. On cut section, the mass contained purulent yellowish-grey fluid within a thick wall (up to 0.5 cm) (Figure 4A). Histopathology of the cyst wall showed well-developed smooth muscles, connective tissue and gastric mucosa, which was the microscopic identity of enteric duplication cyst (Figure 4B).

Postoperatively, the girl was given oral feeding when she was fully alert and was discharged without any complications on the second day after surgery.

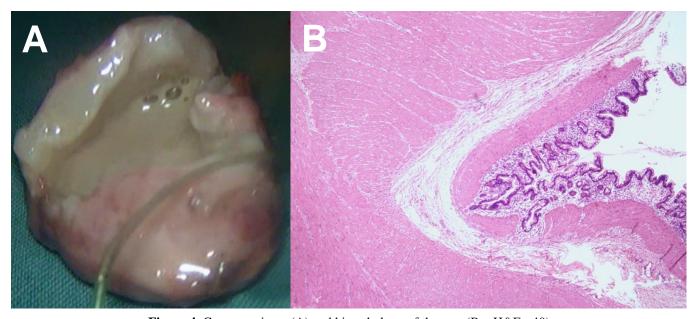

Figure 4. Gross specimen (A) and hispathology of the cyst (B - H&E \times 40)

3. DISCUSSION

duplications are Alimentary tract uncommon malformations occurring anywhere from the mouth to the anus; most commonly in the ileum (33%), followed by the esophagus (20%), colon (13%), jejunum (10%), stomach (7%) and duodenum (5%) [2, 3]. The variety of duplication forms and associated anomalies in the vertebral column, spinal cord, genitourinary system and gastrointestinal tract suggest a multifactorial process in their development [2]. A number of theories have been put forward to explain their pathophysiology, but no single theory accounts for all variants [1, 3]. Enteric duplications can be spherical (or cystic) or tubular, as well as single or multiple [1, 3]. The small duplications were also classified into two types originated in the relation of the vascular supplies to the duplication and concerned bowel: type 1 or parallel type (75.4%) and type 2 or intramesenteric type (24.6%) [22]. Enteric duplications present in a diversity of manners depending on their size, location, adjacencies, and the presence of heterotopic mucosa [1]. They can be found incidentally or by symptoms including abdominal pain, distention, obstruction, perforation, respiratory compromise or as a painless mass [2].

Regardless of the clinical manifestation, three conventional diagnostic criteria proposed by William Ladd have widely been accepted: (1) a well-developed coat of smooth muscle, (2) an epithelial lining containing the mucosa

of the intestinal tract and (3) a close attachment to the digestive tract (usually share a common wall) [1-3, 6]. Many cases of enteric duplications reported were not connected to any part of the intestinal tract, they were called "isolated enteric duplication" [3, 5-21], which is similar to our present case. In clinical, the surgeon can misdiagnosed IED with other diagnosis (e.g. pancreatic pseudocyst, mesenteric tumor, etc.). The IEDs were definitively diagnosed on their histopathology after surgery.

Although most of patients with the enteric duplication are diagnosed in the first 2 years of life [1, 5, 9, 10, 14, 17, 19], it has also been detected at the age of 3 (our patient) as well as older children [6, 20, 23] and adults [8, 11, 12, 15, 16, 18, 21]. Like "typical" enteric duplication cysts, IEDs also have a wide range of manifestation according to their properties and the surrounding organs. Mandhan reported a 2-day-old boy who was diagnosed antenatally with three intra-abdominal cystic lesions near to the stomach on US [9]. Another patient had hematuria and dysuria because the cyst was communicating with the urinary tract [5]. Some patients presented abdominal distension or palpable lump and even obstructive symptoms if the lesions were too big [6, 10, 12, 17, 19]. IEDs can cause acute or chronic anemia because of bleeding [5, 17]. Furthermore, IEDs can be found incidentally by routine medical checkup or by symptoms of other comorbidities [8, 18]. Asymptomatic cysts may be the site of cancer during adult life [11, 23]. Overall, abdominal pain, which can be dull

or intensive, was the most common symptom and may be associated with nausea or vomiting, especially when torsion of the cyst happened [14, 15, 21]. In our patient, the pain occurs in the epigastric area, but it can be anywhere else depending on the location of the lesion [6, 16, 20, 23].

At operation, the lesion of our patient was found close to the Treitz angle, with its vascular pedicle arising from the transverse mesocolon. Retroperitoneum and ileal mesentery seem to be the dominant sites for IEDs, followed by the vicinity of Treitz ligament, mesentery of the descending colon and jejunal mesentery (Table 1). Deng found 22 more cases of IEDs, along with his case, associated with an accessory pancreatic lobe and could therefore cause acute pancreatitis [6]. Most of the IEDs were single but in extremely rare case, multiple IED cysts existed in different sites [9, 10]. As far as we know, our patient was the first to have IED cyst on the mesentery of the transverse colon.

Table 1. Overview of reported isolated alimentary duplication

Reference	Year	Age	Sex	Symptom(s)	Site	Lining epithelium
Ladd [4]	1937	19m	M	Dyspepsia, vomiting	Terminal ileal mesentery	Simple and pseudostratified columnar epithelium
Duncan [7]	1992	7d	(-)	Prenatal diagnosis	The left adrenal gland	Gastrointestinal mucosa
		1d	M	Prenatal diagnosis	Retroperitonum posterior to the pancreatic head	Intestinal mucosa
Steiner [19]	1999	7d	M	Prenatal diagnosis	Mesentery in the vicinity of the Treitz ligament	Gastric mucosa, focal squamous metaplasia
Kim [8]	2003	28y	M	Abdominal mass	Mesentery in the vicinity of the Treitz ligament	Gastric mucosa
Menon [10]	2004	6d	M	Abdominal distension	Terminal ileal mesentery	Gastrointestinal mucosa
		10w	M	Abdominal mass	(1) Mesentery in the vicinity of the duodenojejunal flexure; (2) Ileal mesentery	Gastrointestinal mucosa
Sinha [17]	2006	4d	F	Abdominal mass	Ileal mesentery	Gastric mucosa
Okamoto [13]	2008	27d	M	Prenatal diagnosis	Retroperitonum posterior to the pancreatic tail and stomach	Gastric mucosa
Srivastava [23]	2008	3y	F	Abdominal pain and mass	Terminal ileal mesentery	Gastrointestinal mucosa
Nichols [12]	2011	27y	F	Abdominal mass	Descending colonic mesentery	Columnar mucinous epithelium
Pant [14]	2012	18m	M	Abdominal pain, distension and bilious vomiting	Terminal ileal mesentery	Gastric mucosa
Bal [5]	2014	9m	M	Haematuria, dysuria and anaemia	Retroperitonium, communicating with the right pelviureteric junction	Gastric mucosa
Mandhan [9]	2014	2d	M	Prenatal diagnosis	(1) Proximal jejunal mesentery (2) Retroperitoneum	Small bowel mucosa
Park [15]	2014	36y	F	Abdominal pain	Terminal ileal mesentery	Simple cuboidal-to columnar mucous epithelium and partly gastric mucosa
Sasaki [16]	2018	19y	M	Abdominal pain	Retroperitoneum, between the pancreatic body and transverse mesocolon	Intestine-like mucosa and partly simple columnar epithelium
Xiao-Ming [21]	2018	20y	M	Abdominal pain, vomiting, nausea and abdominal distention	Ileal mesentery	Transition of squamous and glandular epithelia, gastric mucosa and intestinal metaplasia
Nakashima [11]	2019	43y	F	Abdominal pain and mass	Pancreatic head	Gastric mucosa, adenocarcinoma
Tanaka [20]	2019	5y	F	Abdominal pain	Ileal mesentery	Intestinal tissues and pancreatic tissue
Deng [6]	2019	10y	M	Abdominal pain	Tail of the pancreas	Gastrointestinal mucosa and pancreatic tissue
Siragusa [18]	2020	26y	F	Dysmenorrhea	Ileal mesentery	Pseudostratified ciliate epithelium

^{(-):} not mentioned; M: Male; F: Female

Total excision of the lesion was the treatment of choice because it can not only relieve the symptoms but also prevent malignant transformation [6]. Most of the IEDs can be safely removed without interfering the bowel continuity due to dedicated vascular [21, 23]. On the other hand, some cases required resection of adjacent organs for their tight connection

d: day(s); y: years; m: months

[11]. Although the consensus has not been reached on treatment of asymptomatic duplication cyst, surgery is recommended management because the variety of the possible complications may occur in adult life [15]. Laparoscopy should be considered for diagnosis and excision since it is minimally invasive and brings preferable outcome [12, 16].

Histopathologic detections of distinct muscle wall layers and an epithelial lining, are crucial in diagnosing both "typical" enteric duplications and IEDs. Our patient's IED had gastric mucosa, which is the most prevailing type of epithelial lining [21]. Other mucosal types existing in the IEDs include columnar epithelium, small intestinal mucosa, colonic mucosa, or mixed type [15, 16, 18, 21]. Dysplastic change and malignant transformation may arise in adults since the ectopic mucosa present and stimulate persistently [11, 21].

Conclusion

IED cyst is an unusual phenomenon with various manifestations regarding its characteristics and comorbidities. Histopathology plays a major role in definitive diagnosing and gastric mucosa is the dominant type of epithelial lining. Total resection of the cyst without injuring the digestive tract is possible due to no connection between them. The laparoscopic surgery was the preferred choice and its results brought good benefits.

FUNDING

The authors received no financial support for the research, authorship, and/or publication of this article.

CONFLICT OF INTEREST

The authors declare that there is no conflict of interest.

ACKNOWLEDGEMENTS

We are grateful for our colleagues at the Department of General Surgery and Department of Pathology, Children's Hospital #1, Ho Chi Minh City for their great assistance.

ORCID ID

Duy Duc Vu https://orcid.org/0000-0003-1806-5462
Thanh Nguyen Hoai Dinh https://orcid.org/0000-0003-1077-7131
Hieu Trung Dao https://orcid.org/0000-0002-4128-202X

REFERENCES

- Lund DP. Alimentary Tract Duplications. In: Grosfeld JL, O'Neill JA, Fonkalsrud EW, Coran AG, editors. Pediatric Surgery. 2. 7 ed. Philadelphia: Elsevier; 2012. p. 1155-63.
- Russel KW, Holcomb III GW. Alimentary tract duplications. In: Holcomb III GW, Murphy JP, Peter SDS, editors. Holcomb and Ashcraft's Pediatric Surgery. 7 ed. China: Elsevier; 2020. p. 629-40.
- Sangüesa Nebot C, Llorens Salvador R, Carazo Palacios E, Picó Aliaga S, Ibañez Pradas V. Enteric duplication cysts in children: varied presentations, varied imaging findings. Insights Imaging. 2018;9(6):1097-106. Epub 2018/10/11. doi: 10.1007/s13244-018-0660z. PubMed PMID: 30311079.
- Ladd WE. Duplications of the alimentary tract. South Med J. 1937;30(4):363–71. doi: 10.1097/00007611-193704000-00002
- Bal HS, Kisku S, Sen S, Masih D. A retroperitoneal enteric duplication cyst communicating with the right upper ureter in an infant. BMJ case reports. 2014;2014. Epub 2014/05/13. doi: 10.1136/bcr-2013-202449.

- PubMed PMID: 24813198; PubMed Central PMCID: PMCPMC4025355.
- Deng Y, Hu Z, Liao J, Hao W, Hu G. Isolated retroperitoneal enteric duplication cyst associated with an accessory pancreatic lobe. Int J Clin Exp Pathol. 2019;12(8):3089-95. PubMed PMID: 31934150.
- Duncan BW, Adzick NS, Eraklis A. Retroperitoneal alimentary tract duplications detected in utero. Journal of pediatric surgery. 1992;27(9):1231-3. Epub 1992/09/01. doi: 10.1016/0022-3468(92)90796-a. PubMed PMID: 1432538.
- Kim SK, Lim HK, Lee SJ, Park CK. Completely isolated enteric duplication cyst: case report. Abdominal imaging. 2003;28(1):12-4. Epub 2002/12/17. doi: 10.1007/s00261-001-0138-0. PubMed PMID: 12483377.
- Mandhan P, Ehsan TM, Al-Sibai S, Khan AM, Sankhla D. Noncommunicating multiple intra-abdominal enteric duplication cysts. African journal of paediatric surgery: AJPS. 2014;11(3):276-8. Epub 2014/07/23. doi: 10.4103/0189-6725.137344. PubMed PMID: 25047326.
- Menon P, Rao KLN, Vaiphei K. Isolated enteric duplication cysts.
 Journal of pediatric surgery. 2004;39(8):e5-e7. doi: https://doi.org/10.1016/j.jpedsurg.2004.04.040.
- Nakashima S, Yamada T, Sato G, Sakai T, Chinen Y, Itakura H, et al. A case of completely isolated advanced enteric duplication cyst cancer performed partial pancreatectomy. International journal of surgery case reports. 2019;54:83-6. Epub 2018/12/16. doi: 10.1016/j.ijscr.2018.11.060. PubMed PMID: 30553095; PubMed Central PMCID: PMCPMC6297057.
- Nichols KC, Pollema T, Moncure M. Laparoscopically excised completely isolated enteric duplication cyst in adult female: a case report. Surgical laparoscopy, endoscopy & percutaneous techniques. 2011;21(4):e173-5. Epub 2011/08/23. doi: 10.1097/SLE.0b013e318216f301. PubMed PMID: 21857453.
- Okamoto T, Takamizawa S, Yokoi A, Satoh S, Nishijima E. Completely isolated alimentary tract duplication in a neonate. Pediatric surgery international. 2008;24(10):1145-7. Epub 2008/08/16. doi: 10.1007/s00383-008-2220-y. PubMed PMID: 18704455.
- Pant N, Grover JK, Madan NK, Chadha R, Agarwal K, Choudhury SR. Completely isolated enteric duplication cyst associated with a classic enterogenous duplication cyst. J Indian Assoc Pediatr Surg. 2012;17(2):68-70. doi: 10.4103/0971-9261.93966. PubMed PMID: 22529551
- Park JY, Her KH, Kim BS, Maeng YH. A completely isolated intestinal duplication cyst mimicking ovarian cyst torsion in an adult. World journal of gastroenterology. 2014;20(2):603-6. Epub 2014/02/28. doi: 10.3748/wjg.v20.i2.603. PubMed PMID: 24574732; PubMed Central PMCID: PMCPMC3923038.
- 16. Sasaki N, Okamura M, Kanto S, Tatsumi K, Yasuda S, Kawabe A. Laparoscopic excision of a retroperitoneal completely isolated enteric duplication cyst in an adult male: A case report and review of literature. International journal of surgery case reports. 2018;46:1-5. Epub 2018/04/08. doi: 10.1016/j.ijscr.2018.03.035. PubMed PMID: 29626802; PubMed Central PMCID: PMCPMC6000737.
- Sinha A, Ojha S, Sarin YK. Completely isolated, noncontiguous duplication cyst. European journal of pediatric surgery: official journal of Austrian Association of Pediatric Surgery [et al] = Zeitschrift fur Kinderchirurgie. 2006;16(2):127-9. Epub 2006/05/11. doi: 10.1055/s-2006-924004. PubMed PMID: 16685621.
- Siragusa L, Pathirannehalage Don C, Benavoli D, Diacinti D, Manenti G, Pocci M, et al. Completely Isolated Enteric Duplication Cyst and Incidental Neuroendocrine Tumor of the Appendix: A Case Report. The American journal of case reports. 2020;21:e923988. Epub 2020/08/24. doi: 10.12659/ajcr.923988. PubMed PMID: 32829376; PubMed Central PMCID: PMCPMC7467633.
- Steiner Z, Mogilner J. A rare case of completely isolated duplication cyst of the alimentary tract. Journal of pediatric surgery. 1999;34(8):1284-6.
 Epub 1999/08/31. doi: 10.1016/s0022-3468(99)90171-9. PubMed PMID: 10466615.
- Tanaka Y, Nakai G, Tomiyama H, Kurisu Y, Narumi Y. A case report of ectopic pancreatitis in an isolated enteric duplication cyst. BMC Surgery. 2019;19(1):64. doi: 10.1186/s12893-019-0531-7.
- Xiao-Ming A, Jin-Jing L, Li-Chen H, Lu-Lu H, Xiong Y, Hong-Hai Z, et al. A huge completely isolated duplication cyst complicated by torsion and lined by 3 different mucosal epithelial components in an adult: A case report. Medicine (Baltimore). 2018;97(44):e13005-e. doi: 10.1097/MD.00000000000013005. PubMed PMID: 30383655.
- Li L, Zhang JZ, Wang YX. Vascular classification for small intestinal duplications: experience with 80 cases. Journal of pediatric surgery.

- 1998;33(8):1243-5. Epub 1998/08/29. doi: 10.1016/s0022-3468(98)90159-2. PubMed PMID: 9721995.
- 23. Srivastava P, Gangopadhyay AN, Kumar V, Upadhyaya VD, Sharma SP, Jaiman R, et al. Noncommunicating isolated enteric duplication cyst in

childhood. Journal of pediatric surgery. 2009;44(7):e9-e10. Epub 2009/07/04. doi: 10.1016/j.jpedsurg.2009.03.041. PubMed PMID: 19573650.